SIDDOJU SAKKUBHAI 23/04/2022 14:00:20

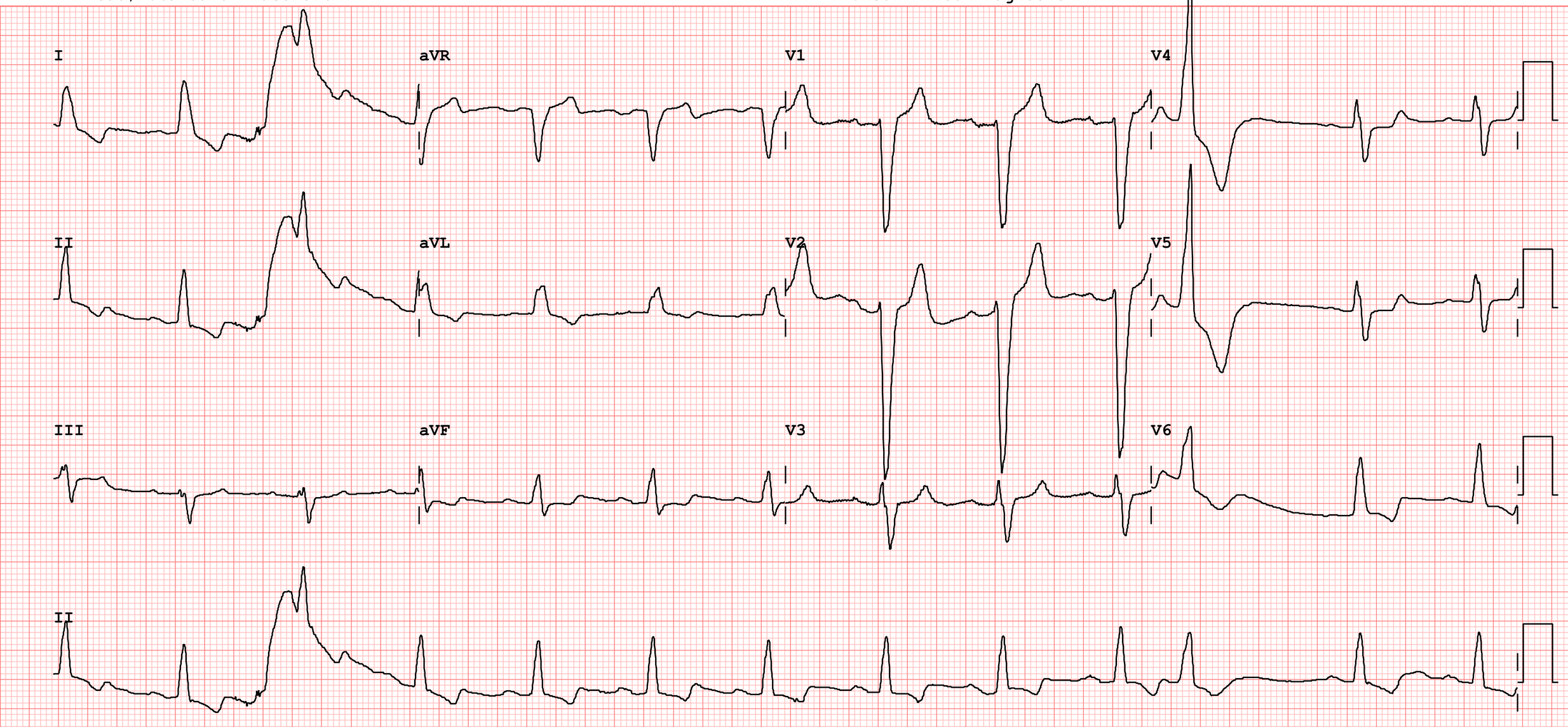
77 Years Female SRINIVASA HEART CENTRE,HNK,WGL.

Rate	75	. SINUS RHYTHM	normal P axis, V-rate 50- 99
RR	800	. VENTRICULAR PREMATURE COMPLEX	V complex w/ short R-R interval
PR	185	. LEFT BUNDLE BRANCH BLOCK	QRSd>120, broad/notched R
QRSD	144	. BASELINE WANDER IN LEAD(S) V2,V3,V6	
QT	362		
QTcB	405		
QTcF	390		
--AXIS--			
P	51		
QRS	16		
T	192		

- ABNORMAL ECG -

12 Lead; Standard Placement

Unconfirmed Diagnosis



Device: Speed: 25 mm/sec Limb: 10 mm/mV Chest: 10.0 mm/mV F 60~ 0.15-150 Hz 100B CL P?